



# Images of Cutaneous Anthrax at Different Stages

Early Lesions



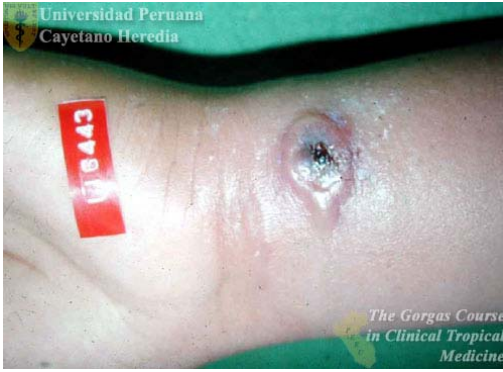

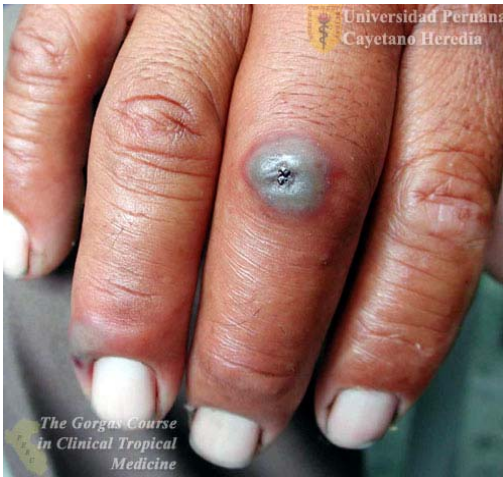

Late Lesions



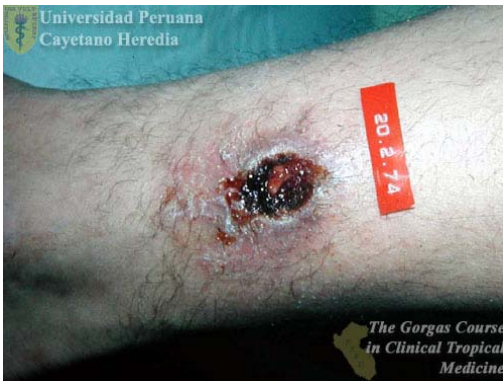

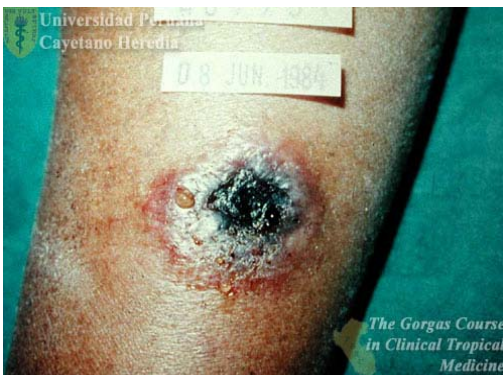

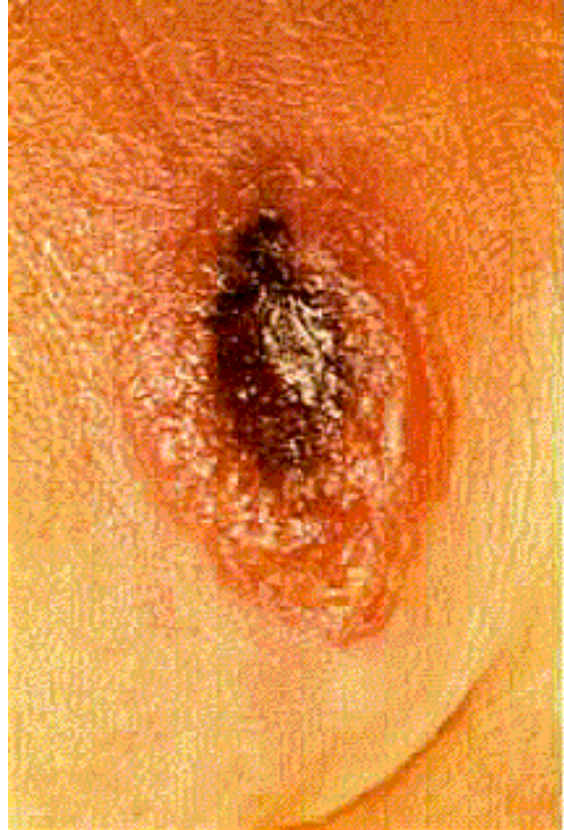

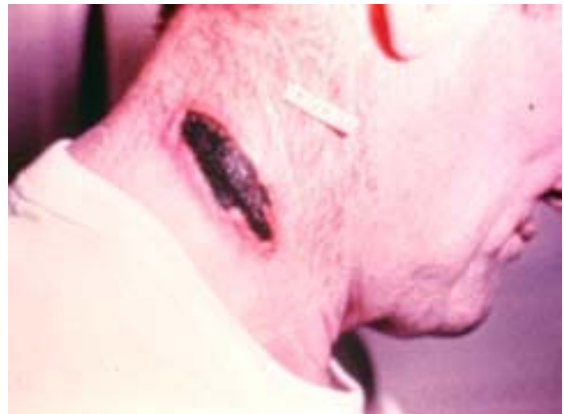

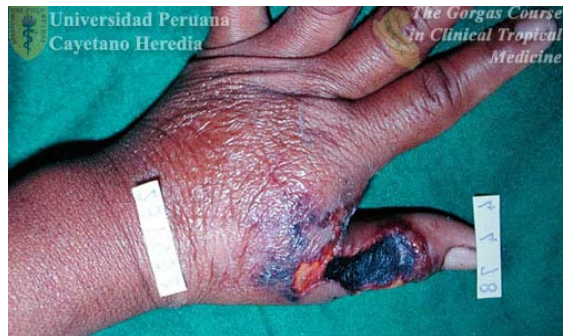

Late Lesions